

International Journal of Medical Science and Innovative Research (IJMSIR)

IJMSIR: A Medical Publication Hub Available Online at: www.ijmsir.com

Volume - 6, Issue - 2, March - 2021, Page No.: 309 - 313

A case of concomitant diaphragmatic and ventral eventration mimicking a high intestinal obstruction

¹Dr. Anwar Rahali, Department of Visceral Surgery II, Mohammed V Military Teaching Hospital, Rabat, Morocco.

²Pr. Mohammed Elfahssi, Department of Visceral Surgery II, Mohammed V Military Teaching Hospital, Rabat, Morocco.

³Pr. Mbarek Yaka, Department of Visceral Surgery II, Mohammed V Military Teaching Hospital, Rabat, Morocco.

⁴Pr. Abderrahman Elhjouji, Department of Visceral Surgery II, Mohammed V Military Teaching Hospital, Rabat, Morocco.

⁵Pr. Ehirchiou Abdelkader, Department of Visceral Surgery II, Mohammed V Military Teaching Hospital, Rabat, Morocco.

⁶Pr. Abdelmounaim Ait Ali, Department of Visceral Surgery II, Mohammed V Military Teaching Hospital, Rabat, Morocco.

Corresponding Author: Dr. Anwar Rahali, Department of Visceral Surgery II, Mohammed V Military Teaching Hospital, Rabat, Morocco.

Citation this Article: Dr. Anwar Rahali, Pr. Mohammed Elfahssi, Pr. Mbarek Yaka, Pr. Abderrahman Elhjouji, Pr. Ehirchiou Abdelkader, Pr. Abdelmounaim Ait Ali, "A case of concomitant diaphragmatic and ventral eventration mimicking a high intestinal obstruction", IJMSIR- March - 2021, Vol – 6, Issue - 2, P. No. 309 – 313.

Type of Publication: Case Report

Conflicts of Interest: Nil

Abstract

Diaphragmatic-abdominal eventration is a rare cause of respiratory and digestive disorders. We report the case of a 75-year-old patient with other comorbidities and risk factors explaining the etiology of his symptoms. The thoraco-abdominal scanner was the key diagnostic examination while guiding the choice of the operating strategy. He underwent a cure for eventration by the placement of a large bifacial intraperitoneal plate associated with an aponeurotic plasty.

Keywords: Diaphragmatic eventration - abdominal eventration - dyspnea - vomiting - CT scan - surgery - bifacial intraperitoneal plate.

Introduction

Any dehiscence behind a surgical scar should be considered as an eventration, even in the absence of swelling. Therefore, abdominal eventrations are the dehiscences of musculo-aponeurotic plane of the abdominal wall and diaphragmatic eventrations are defined by a permanent elevation of a thinned or degenerated hemidiaphragm without solution of continuity [3,4]. This postoperative complication is easy to diagnose, especially with the progress of imaging. The treatment is based essentially on prosthetic reinforcement to obtain the best results by restoring the anatomy of the abdominal wall. We report the case of a patient who presents with concomitant symptomatic diaphragmatic and abdominal eventration of postoperative origin.

Case report

Mr. RO, 75 years old, with antecedents of hypertension, type II dibetes and coronary artery disease (stenosis of the right coronary, the circumflex and anterior interventricular artery) for which he was treated by coronary quadripontage in 1999 with thoraco-phrenolaparotomy as the surgical approach (figure 1). For the past 3 months he has had intermittent episodes of postprandial vomiting accompanied by tolerable dyspnea. The physical examination revealed on the abdominal surgical scar that extends over the thorax, a reducible swelling having expansile impulse on coughing with a muscle orifice measuring 2 cm.

A thoraco-abdominal CT with injection of iodinated contrast agent was requested showing an ascension of the omentum in retro-costoxiphoid without diaphragmatic interruption (figure 2) with a median parietal defect of 20 mm in the subxiphoid (figure 3).

The surgical indication was established. He underwent a cure for eventration by the placement of a large bifacial intraperitoneal plate. After releasing the ventral sac and its resection, an organ reduction was performed with verification of their vitality (Figure 4). A detachment of the pre-aponeurotic plane and its plasty at the end of the operation were performed. The plate was fixed to the abdominal wall and to the diaphragm circumferentially by many separate stitches of nonabsorbable suture thread (figures 5 and 6).

The postoperative surveillance was without abnormalities. Ten months after the surgery, the patient presented no complications and no signs of recurrence.

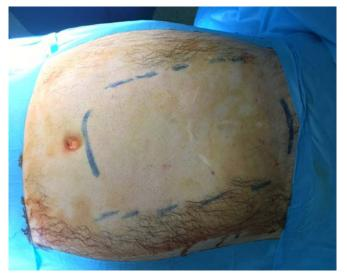

Figure 1: image showing thoraco-laparotomy scar with aponeurotic detachment boundary tracing.

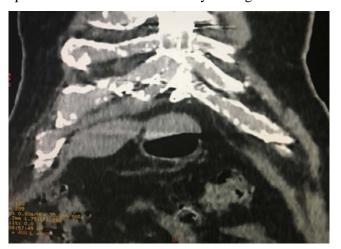

Figure 2: frontal CT view showing the ascension of the omentum in retro-costoxiphoid without diaphragmatic interruption

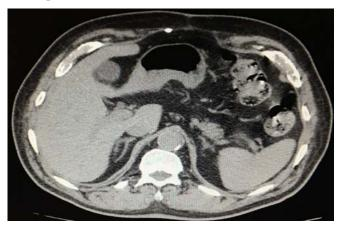

Figure 3: transverse CT scan showing the median parietal defect with omental content

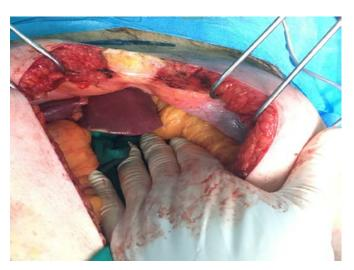

Figure 4: intraoperative image after resection of the hernial sac and reduction of intra-abdominal organs

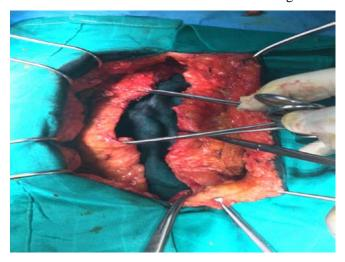

Figure 5: intraoperative image showing the aponeurotic detachment.

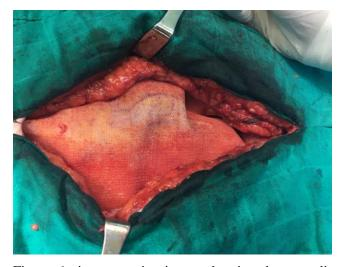

Figure 6: intraoperative image showing the spreading and fixation of the bifacial intraperitoneal plate

Discussion

Abdominal eventration is due to a rupture of the musculo-aponeurotic plane in most cases after a surgical incision [1-4]. As for the diaphragmatic eventration means essentially an abnormal elevation of the diaphragm. It can be congenital or acquired. For the latter, also called diaphragmatic paralysis or paresis, often results from thoracic surgery [1-2-3].

Diaphragmatic eventration in our context is due to partial paralysis of the diaphragm secondary to iatrogenic damage of the phrenic nerve. Other etiologies of phrenic nerve involvement are described: neurogenic diseases such as myelitis, viral encephalitis as well as the special case of amyotrophic neuralgia or Parsonage and Turner syndrome. It is an idiopathic inflammatory disease affecting several cervical nerve roots; it generally does not require surgical treatment given its usually favorable evolution [12].

The diaphragmatic-abdominal eventration association is favored by undernutrition, obesity, parietal infection or ischemia, iterative interventions on the same site as well as abdominal hyperpressure which occurs during coughing, vomiting and meteorism [4].

Diaphragmatic eventration can be complete or partial, anterior or more rarely posterior, mainly affecting the right dome. It can be asymptomatic or responsible for respiratory or digestive disorders [5] as in the case of our patient.

In chest radiography, diaphragmatic eventration is manifested by an ascension of a diaphragmatic dome associated in fluoroscopy with a decrease in the kinetics of the raised dome [5]. The CT scan is indicated in the etiological investigation thanks to multiplanar reconstructions which allow a precise study of the diaphragm in search of a discontinuity signing the rupture [6-7]. Partial, anterior or posterior eventrations

justify an ultrasound exploration in order to eliminate a subdiaphragmatic mass [6]. These localized eventrations can pose diagnostic problems with anterior or posterior diaphragmatic hernias, which are most often resolved by CT scan (search for the diaphragmatic defect) [8]. In our case, the imaging is in favor of an ascension of the omentum in retrocostoxiphoid without diaphragmatic interruption with a median parietal defect. MRI may be proposed in questionable forms after CT scan [9-10].

In the anterior retro-costoxiphoidal forms, the differential diagnosis arises essentially with Morgagni-Larrey hernia [11] as well as tumors or pseudotumors of the cardiophrenic angle including: pleuropericardial cyst, lipoma, hypertrophy of the fringes pericardium, pleural fibroma or ectopic thymoma [12].

Complications are rare in retro-costo-xiphoid eventrations except if there is an associated abdominal eventration, the case of our patient. They mainly occur when the eventrations contain a hollow viscus [13], and this risk of complications is increased in certain situations such as obesity or pregnancy. The types of complications are the same as those seen in eventrations of the abdominal wall: strangulation of a digestive loop, bowel obstruction, and organ perforation [14].

The surgical indication is established to treat the impact of diaphragmatic eventration and abdominal association. The laparotomic approch is recommended for the concomitant retro-costoxiphoid and abdominal form [1-15]. The main advantage of the abdominal approach is the direct visualization of the contents of the sac after reduction and the evaluation of organs vitality [1-16-17]. The repair of the diaphragmatic defect is accomplished either by direct suturing where tension-free closure is possible, or by interposing a

large nonabsorbable polyester mesh plate secured to the abdominal wall and to the diaphragm circumferentially by many separate stitches of nonabsorbable suture thread [1-18], as in our case.

The surgical outcomes of this surgical intervention are usually simple and the postoperative recurrence rate is extremely low [16].

Conclusion

The concomitant diaphragmatic and abdominal eventration is a rare cause of respiratory and digestive symptoms. It is diagnosed essentially by thoraco-abdominal CT scan. Surgical treatment with the placement of a large bifacial intraperitoneal plate covering the diaphragm and the entire abdominal cavity is the most effective therapeutic means.

References

- P. Ortega-Deballon and al: Traitement chirurgical des éventrations diaphragmatiques. EMC -Techniques chirurgicales - Appareil digestif. 2018. Volume 35, Issue 2. Pages 1-7.
- Abhiram Challa and al. A CASE OF DIAPHRAGMATIC EVENTRATION MIMICKING CONSTRICTIVE PERICARDITIS. Journal of the American College of Cardiology. 2020. Volume 75, Issue 11, Supplement 1. Pages 2869-2869.
- 3. Dario O. Fauza, Jay M. Wilson. LIVRE Congenital Diaphragmatic Hernia. 2016. Chapter 33, 543-573
- 4. A. Gainant, F. Fredon. Chirurgie des éventrations de la paroi abdominale. Volume 8 > n°4 > n°4 > n°4 > 165
- 5. C. Baunin. LIVRE PATHOLOGIE PARIÉTALE ET DIAPHRAGMATIQUE. 2013. CHAPITRE 11, 689-723.
- 6. O'Sullivan P, O'Dwyer H, Munk PL, Muller N: Soft tissue tumours and mass-like lesions of the

- chest wall: a pictorial review of CT and MR imaging. Br J Radiol 2007; 80: pp. 574-580.
- Cheynel, N and al. Traitement chirurgical des ruptures traumatiques du diaphragme. Techniques chirurgicales - Appareil digestif. 2020. Volume 37, Issue 1. Pages
- Iochum S, Ludig T, Walter F, et al: Imaging of diaphragmatic injury: a diagnostic challenge?
 Radiographics 2002; 22: pp. S103-S118
- Shanmuganathan K, Killeen K, Mirvis SE, and White CS: Imaging of diaphragmatic injuries. J Thorac Imaging 2000; 15: pp. 104-111
- 10. Shanmuganathan K, Mirvis SE, White CS, and Pomerantz SM: MR imaging evaluation of hemidiaphragms in acute blunt trauma: experience with 16 patients. Am J Roentgenol 1996; 167: pp. 397-402
- Abraham V, Myla Y, Verghese S, Chandran BS.
 Morgagni-Larrey hernia a review of 20 cases.
 Indian J Surg 2012;74:391–5.
- F. Le Pimpec-Barthes and al :Surgical treatment of diaphragmatic eventrations and paralyses. Revue des Maladies Respiratoires. 2010. Volume 27, Issue 6. Pages 565-578
- 13. KATHERINE AXON and al: SYMPTOMATIC DIAPHRAGMATIC EVENTRATION REQUIRING DIAPHRAGMIC PLICATION: A RARE CAUSE OF PROGRESSIVE DYSPNEA ON EXERTION. Chest annual meeting. 2018. Volume 154, Issue 4, Supplement. Pages 1072A-1072A.
- 14. Chen Y, Hou Q, Zhang Z, Zhang J, Xi M. Diaphragmatic hernia during pregnancy: a case report with a review of the literature from the past 50 years. J Obstet Gynaecol Res 2011;37:709-14.

- 15. Fukami T, Konoeda C, Kitano K, Sakamoto M, Sano A, Yoshida Y, et al. Iatrogenic diaphragmatic hernia following partial resection of the lung via video-assisted thoracoscopy. Kyobu Geka 2010;63:1151–4.
- 16. Brown SR, Horton JD, Trivette E, Hofmann LJ, Johnson JM. Bochdalek hernia in the adult: demographics, presentation, and surgical management. Hernia 2011;15:23–30.
- 17. Thoman DS, Hui T, Phillips EH. Laparoscopic diaphragmatic hernia repair. Surg Endosc 2002;16:1345–9
- 18. A. Legras, P. Mordant, F. Le Pimpec-Barthes, M. Riquet. Hernies diaphragmatiques à manifestations respiratoires de l'adulte. juillet 2016. EMC − Pneumologie. Volume 13 > n∘3. 6-048-C-10.